

PennHIP Report

Referring Veterinarian: Dr Steve Escobar	Clinic Name: Springfield Veterinary Center (VA)
Email: svclvt@gmail.com	Clinic Address: 4416 Springfield Rd Glen Allen, VA 23060
	Phone: (804) 270-7274
	Fax: (804) 270-1317

Patient Information

Client: White, Felicia & Jerry	Tattoo Num:
Patient Name: Allie	Patient ID: 12490-1
Reg. Name: The Golden Garden's Sweet Alice	Registration Num: SS16702905
PennHIP Num: 169513	Microchip Num: 981020031823029
Species: Canine	Breed: GOLDEN RETRIEVER
Date of Birth: 06 Feb 2020	Age: 24 months
Sex: Female	Weight: 58 lbs/26.3 kgs
Date of Study: 23 Feb 2022	Date Submitted: 23 Feb 2022
Date of Report: 24 Feb 2022	

Findings

Distraction Index (DI): Right DI = 0.42, Left DI = 0.33.
Osteoarthritis (OA): No radiographic evidence of OA for either hip.
Cavitation/Other Findings: No cavitation present.

Interpretation

Distraction Index (DI): The laxity ranking is based on the hip with the greater laxity (larger DI). In this case the DI used is 0.42.

OA Risk Category: The DI is between 0.31 and 0.49. This patient is at mild risk for hip OA.

Distraction Index Chart:



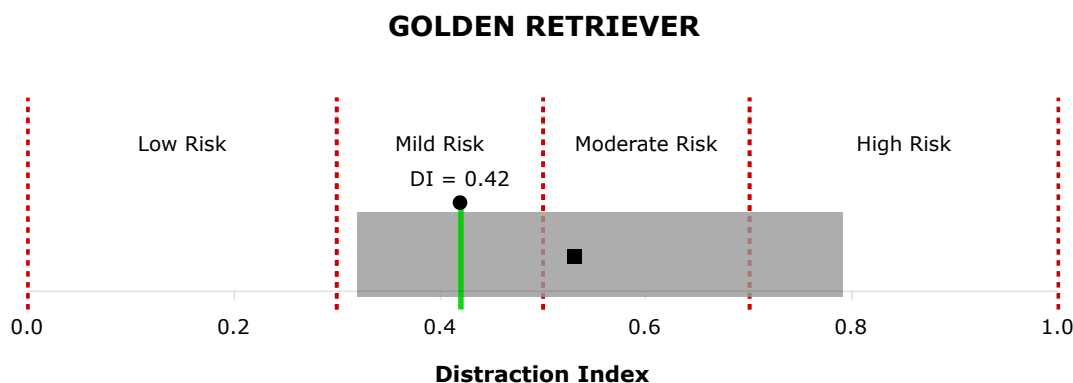

BREED STATISTICS: This interpretation is based on a cross-section of 23790 canine patients of the GOLDEN RETRIEVER breed in the AIS PennHIP database. The gray strip represents the central 90% range of DIs (0.32 - 0.79) for the breed. The breed average DI is 0.53 (solid square). The patient DI is the solid circle (0.42).

SUMMARY: The degree of laxity (DI = 0.42) falls within the central 90% range of DIs for the breed. This amount of laxity places the hip at a mild risk to develop hip OA. **No radiographic evidence of OA for either hip.**